# **Case Report**

Middle East Journal of Cancer; October 2021 12(4): 613-617

# Synchronous Hodgkin's Lymphoma and Adenocarcinoma of the Lung with Metachronous Squamous Cell Carcinoma of Esophagus – A Rare Case Report

Aswin A. Nagarajan\*\*, MD, Ganesharajah Selvaluxmy\*, MD, Ramya Ravichandar\*\*, MD, Shirley Sundersingh\*\*\*, MD

\*Department of Radiation Oncology, Cancer Institute (WIA), Adyar, Chennai, India \*\*Department of Pharmacology, Sree Balaji Medical College and Hospital, Chennai, India \*\*\*Department of Pathology, Cancer Institute (WIA), Adyar, Chennai, India

Please cite this article as: Nagarajan AA, Selvaluxmy G, Ravichandar R, Sundersingh S. Synchronous Hodgkin's lymphoma and adenocarcinoma of the lung with metachronous squamous cell carcinoma of esophagus – a rare case report. Middle East J Cancer. 2021;12(4):613-7. doi: 10.30476/mejc.2021.85886.131 4.

## **Abstract**

The patients with multiple malignancies are difficult to diagnose as one malignancy may be indolent and usually diagnosed as an incidental finding, while proceeding with staging work-up for the other malignancy. Treating such patients is even more difficult due to the issues related to sequencing the treatment for each of them. We report a case study where a patient was diagnosed with dual malignancies (Hodgkin's lymphoma and adenocarcinoma lung) and was treated for both malignancies sequentially. The patient had five years of disease-free survival and was kept under follow-up. He was diagnosed with metachronous malignancy, squamous cell carcinoma of esophagus, and underwent treatment for the same condition.

*Keywords:* Hodgkin's lymphoma, Adenocarcinoma, Squamous cell carcinoma, Disease-free survival, Case report

# Introduction

The improvement in the survival rates of cancer patients is attributed to effective treatment and enhanced diagnostic methodology; in this regard, the number of synchronous and metachronous malignancies has increased, ranging from 0.734 to 11.3%. Synchronous cancers are defined as malignant tumors that present either simultaneously or within a six-month period of

identifying the original tumor, each of which must be distinct with no possibility of one being the metastasis of the other.<sup>2</sup> Cancers diagnosed beyond the six-month interval are referred to as metachronous. The possible reasons for their incidence are genetic predisposition, environmental factors, or the treatment associated with other malignancies.<sup>3</sup> National Cancer Institute's Surveillance,

# \*Corresponding Author:

Aswin Nagarajan, MD
Department of Radiation
Oncology, Cancer Institute
(WIA), Sardar Patel Road,
Adyar, Chennai, India
Tel: +914422350131
Email: ashwinnagu@rediffmail.com



Received: March 28, 2020; Accepted: May 15, 2021

Epidemiology and End Results Program (SEER) reported that about one in six cancer patients would develop second malignant neoplasm in their future life.<sup>4</sup> The patient whom we are reporting had synchronous primary (Hodgkin's lymphoma and adenocarcinoma lung) and was initially treated for lymphoma first since the lung malignancy was thought as a part of lymphoma metastasis (Stage IV). He was then diagnosed as synchronous lung primary and was treated accordingly. The patient was kept under followup and after a disease-free survival of 5 years, he developed metachronous esophageal cancer and underwent treatment for esophageal cancer. The importance of this patient's case report is the usage of appropriate diagnostic tools, sequencing of treatment, constant follow-up and multidisciplinary approach to improving the diagnostic ability, and delivering appropriate treatment which ultimately resulted in improved survival and quality of life.

## **Case Presentation**

A 70-year-old male with no known comorbidity and an ex-smoker for 10 years was assessed for swelling in the neck for eight months duration and loss of weight for a year. The patient presented to us after cervical lymph node biopsy which was reported as Hodgkin's lymphoma (mixed cellularity) in 2010.

On examination at the time of presentation, the patient was hemodynamically stable with right cervical adenopathy. Positron emission tomography - computed tomography (PET-CT) imaging (Figure 1) revealed a small  $2.2 \times 1.8$  cm spiculated mass (Figure 2) in the left upper lobe with a small mediastinal adenopathy. Abdominal imaging revealed only mild splenomegaly with hypodense nodule. Few small peripancreatic and para aortic nodes were detected with increased SUV of 4.0. The patient was staged as Hodgkin's lymphoma stage III AS/IV (Lung).

He was reassessed with Interim PET after three cycles of ABVD which showed complete response of cervical and retroperitoneal nodes and splenic nodule. However, the left upper lobe nodule

showed a significant uptake of 7.5 SUV with small residual mediastinal nodes.

Following the completion of six chemotherapy cycles, the patient underwent Chamberlain's procedure and Wedge resection of left upper lobe lung mass. Postoperative histopathology revealed adenocarcinoma grade II. The subject underwent radical radiotherapy and received 60Gy to primary and 50Gy to mediastinal nodes using rapid arc technique (Figure 3). He was started on Tablet Geftinib in view of EGFR exon 19 mutation.

Patient was on kept on a regular follow-up and he presented after two years in May 2014 with the complaints of dysphagia. Upper GI endoscopy revealed growth in the lower thoracic esophagus and the biopsy was suggestive of squamous cell carcinoma. Figure 4 shows the microscopic appearance of all the three malignancies of the patient.

PET imaging at that time (Figures 5 and 6) revealed growth in the distal thoracic esophagus short of OG junction with perioesophageal nodes and luminal compromise (SUV 11.8). Post radiation changes with bronchiectasis and irregular consolidatory changes were also observed in the left lung field.

As the patient was not keen on surgical management, he received palliative radiotherapy using conventional technique and showed symptomatic improvement. On follow-up after six months, the patient presented back with dysphagia. Upper GI endoscopy showed circum-

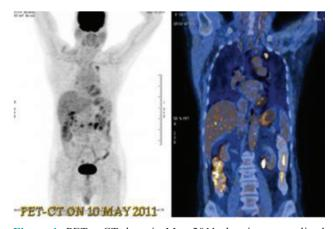

**Figure 1.** PET – CT done in May 2011 showing generalized adenopathy with increased uptake in the nodes. PET – CT: Positron emission tomography - Computed tomography

ferential growth in the mid/lower thoracic esophagus 28 to 32cm. Biopsy suggested squamous cell carcinoma. The patient underwent palliative stenting in January 2015 and his last follow-up was in April 2015.

# **Discussion**

Although synchronous malignancies are rare, it is mandatory to diagnose them at a proper time in order to sequence the treatment. Patients should be advised for a constant follow-up for identifying the side effects as well as diagnosing the occurrence of new primaries as was evident in our case. The incidence of second malignancy, especially esophageal malignancy, was 1% after ABVD chemotherapy and 4% after chemo radiotherapy.<sup>5</sup> The maximum dose received by oesophagus during the treatment of lung cancer is 54 Gy. The esophageal malignancy occurs just at the lower end of radiation field. It fits the Cahan's criteria<sup>6</sup> for radiation-induced second malignancies.

The metachronous malignancy in our case might have been induced by chemotherapy, radiation, or chemoradiation, or might have arisen as de novo. Surgery was not contemplated for esophageal malignancy due to the patient's unwillingness. Chemotherapy was not considered given the patient's age and his poor performance status. Radiotherapy beyond 40Gy was not contemplated for oesophagus due to re-irradiation complications. The patient had clinical complete response following radiotherapy as is evident

from the follow-up of upper gastrointestinal (GI) endoscopy finding. However, in due course, the patient developed recurrence and underwent palliative stenting and had a reasonably good quality of life.<sup>8</sup>

The secondary malignancies which develop after Hodgkin's lymphoma can be classified into either solid (lung, skin, breast, and gastrointestinal) or hematological (leukemia, myelodysplastic syndromes, non-Hodgkin's lymphoma). The chemotherapy associated secondary malignancies are mostly leukemia and lymphoma, whereas radiotherapy induced malignancies are mostly solid organ malignancies. 10

In female patients, the most prevalent malignancy associated with mediastinal irradiation and extended field radiotherapy is breast cancer. Alkylating agents of chemotherapy are associated with increased risk of second malignancies, but the risk of ABVD regimen is negligible. Although BEACOPP regimen was associated with a small increase in the risk of acute myeloid leukemia and myelodysplasia, the overall rate of secondary malignant disease did not increase compared with other chemotherapy regimens. 12

Although patients with Hodgkin's lymphoma run a risk of developing other conditions, such as cardiac failure, coronary disease, stroke, endocrine dysfunction, and peripheral neuropathy, secondary malignancies should always be heeded, particularly in patients who are long-time survivors. Although our patient did not develop treatment associated major morbidity (non-

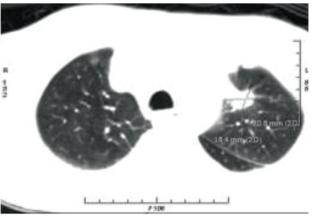

Figure 2. CT Image shows spiculated mass in the left lung-upper lobe. CT: Computed tomography

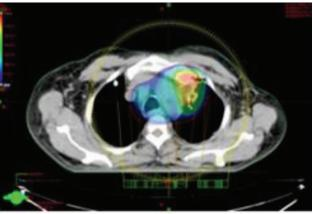

**Figure 3.** This image shows radiotherapy plan using rapid arc technique to mass in the left upper lobe and the mediastinum.

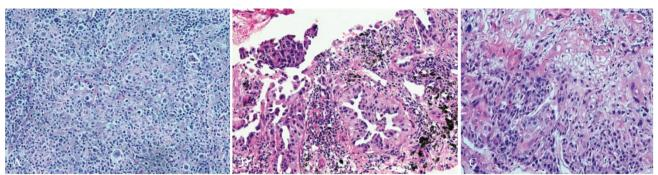

**Figure 4.** This figure shows the microscopic appearance of non-Hodgkin's lymphoma (H & E, 10×) (A), adenocarcinoma lung (H & E, 10×) (B), and squamous cell carcinoma esophagus (H & E, 10×) (C).

PET – CT: Positron emission tomography - Computed tomography

oncological), he developed secondary malignancies. Hence it is recommended to look for all types of morbidity, including secondary malignancy at follow-up.

## **Conclusion**

With advancements in Science and Technology, we are able to detect synchronous malignancies and able to treat them effectively. 13 Patient should be insisted on constant follow-up to identify metachronous malignancies. Our case report is one of the examples for both the above. With proper treatment sequencing, and constant follow-up, patient was able to live for 5 years. This shows that appropriate investigations, proper treatment sequencing and constant follow-up are mandatory for all patients diagnosed with malignancy. These kinds of malignancies should be treated with the

joint effort of medical, surgical and radiation oncologists, radiotherapists, medical physicists, psycho-oncologists, nurses, dieticians, and other paramedical staff in order to make the treatment more effective.

# **Informed Consent**

Informed consent was obtained from the patient.

# **Conflict of Interest**

None declared.

## References

 Aydiner A, Karadeniz A, Uygun K, Tas S, Tas F, Disci R, et al. Multiple primary neoplasms at a single institution: Differences between synchronous and metachronous neoplasms. Am J Clin Oncol.

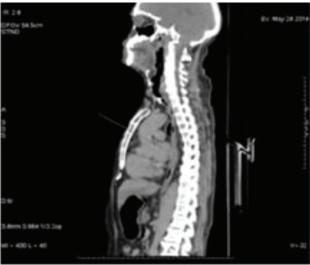

**Figure 5.** CT shows growth in the distal esophagus with increased uptake.

CT: Computed tomography

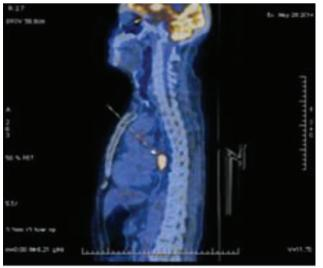

**Figure 6.** Positron emission tomography shows growth in the distal esophagus with increased uptake.

- 2000;23:364-70.
- Rasmy A, Faris M, Saber K, Schumacher U. A case report for three different malignancies in one patient. *Cogent Medicine*. 2015; 2. 992155. doi: 10.1080/2331205X.2014.992155.
- 3. Takalkar U, Asegaonkar BN, Kodlikeri P, Asegaonkar S, Sharma B, Advani SH. An elderly woman with triple primary metachronous malignancy: A case report and review of literature. *Int J Surg Case Rep.* 2013;4:593-6.
- 4. Wood ME, Vogel V, Ng A, Foxhall L, Goodwin P, Travis LB. Second malignant neoplasms: Assessment and strategies for risk reduction. *J Clin Oncol.* 2012;30: 3734-45.
- Sale KA, Wallace DI, Girod DA, Tsue TT. Radiationinduced malignancy of the head and neck. *Otolaryngol Head Neck Surg.* 2004;131(5):643-5. doi:10.1016/j. otohns.2004.05.012.
- Tokuchi Y, Kamachi M, Harada M, Hasegawa M, Mishina T, Yamashiro K et al. Synchronous triple lung cancers after treatment for non-Hodgkin's lymphoma: metachronous quadruple cancers. *Intern Med*. 2003;42(10):1031-4. doi:10.2169/internalmedicine.42.1031.
- Penn I. Second neoplasms following radiotherapy or chemotherapy for cancer. *Am J Clin Oncol*. 1982;5(1): 83-96.
- Madhusudhan C, Saluja SS, Pal S, Ahuja V, Saran P, Dash NR, et al. Palliative stenting for relief of dysphagia in patients with inoperable esophageal cancer: impact on quality of life. *Dis Esophagus*. 2009;22(4):331-6. doi:10.1111/j. 1442-2050.2008.00906.x.
- 9. Cote GM, Canellos GP. Can low-risk, early-stage patients with Hodgkin lymphoma be spared radiotherapy? *Curr Hematol Malig Rep.* 2011;6(3):180-6. doi:10.1007/s11899-011-0088-8.
- 10. Swerdlow AJ, Higgins CD, Smith P, Cunningham D, Hancock BW, Horwich A, et al. Second cancer risk after chemotherapy for Hodgkin's lymphoma: a collaborative British cohort study. *J Clin Oncol.* 2011; 29: 4096-104. doi: 10.1200/JCO.2011.34.8268.
- 11. Franklin J, Pluetschow A, Paus M, Specht L, Anselmo AP, Aviles A, et al. Second malignancy risk associated with treatment of Hodgkin's lymphoma: meta-analysis of the randomised trials. *Ann Oncol*. 2006;17(12):1749-60. doi:10.1093/annonc/mdl302.
- Engert A, Diehl V, Franklin J, Lohri A, Dörken B, Ludwig WD, et al. Escalated-dose BEACOPP in the treatment of patients with advanced-stage Hodgkin's lymphoma: 10 years of follow-up of the GHSG HD9 study. *J Clin Oncol*. 2009; 27: 4548-54. doi: 10.1200/ JCO.2008.19.8820.
- 13. van Leeuwen FE, Klokman WJ, Hagenbeek A, Noyon R, van den Belt-Dusebout AW, van Kerkhoff EH, et al. Second cancer risk following Hodgkin's disease: a

20-year follow-up study. *J Clin Oncol*. 1994;12(2):312-25. doi:10.1200/JCO.1994.12.2.312.