

Conservative Management of Postpartum HELLP Syndrome and Intraparenchymal Liver Hematoma; A Case Report

Manouchehr Ghorbanpour¹, Hamid Reza Makarchian^{1*}, Babak Yousefi¹, Mehrdad Taghipour¹

¹Department of Surgery, School of Medicine, Hamedan University of Medical Sciences, Hamedan, Iran

*Corresponding author: Hamid Reza Makarchian Address: Department of Surgery, School of Medicine, Hamedan University of Medical Sciences, Hamedan, Iran. Tel: +98-81-32640020; Fax: +98-81-32640020 e-mail: hr.makarchian@umsha.ac.ir

ABSTRACT

The HELLP syndrome is an important variant of pre-eclampsia which is known by triad of hemolysis (H), elevated liver enzymes (EL) and low platelet count (LP). Intraparenchymal liver hematoma is a rare and important complication of HELLP syndrome which is a life threatening condition. The incidence of intraparenchymal hematoma of the liver has been reported to vary from 1 in each 40,000 to 250,000 deliveries worldwide. Herein we report a case of intraparenchymal liver hematoma following HELLP syndrome. An 18 year- old woman with moderate to severe preeclampsia after delivery, presented with Right upper quadrant (RUQ) pain and tachycardia and significant drop in hemoglobin level. Ultrasonography revealed intraparenchymal liver hematoma. This finding was also confirmed by computerized tomography (CT)-scan. Conservative treatment was applied and the patient improved without need of any surgical intervention. Spontaneous hepatic hematoma should always be considered as a life threatening and important complication of HELLP syndrome during pregnancy and it can be managed conservatively in a hemodynamically stable patient.

Keywords: Hematoma; HELLP syndrome; Liver; Postpartum.

Please cite this paper as:

Ghorbanpour M, Makarchian HR, Yousefi B, Taghipour M. Conservative Management of Postpartum HELLP Syndrome and Intraparenchymal Liver Hematoma; A Case Report. *Bull Emerg Trauma*. 2019;7(2):196-198. doi: 10.29252/beat-070218.

Introduction

The HELLP syndrome is an important variant of preeclampsia which is known by the triad of hemolysis (H), elevated liver enzymes (EL) and low platelet count (LP) [1]. Intraparenchymal liver hematoma is a rare and important complication of HELLP which is considered life threatening [2]. The incidence rate has been reported to vary between 1 in 40,000 to 250,000 deliveries worldwide [3]. The right liver lobe is the common site of hematoma [3] and the mortality and morbidity of both mother and neonate is increased significantly [4]. The major symptoms are sudden onset of the epigastric and right upper quadrant (RUQ) pain that usually radiate to back [4]. The situation would be diagnosed by ultrasound, computed tomography or magnetic resonance imaging [5]. The abrupt management of the condition is required to decrease the maternal and neonatal morbidity and mortality [1-3]. We herein report a case of intraparenchymal liver hematoma following HELLP syndrome.

Received: September 10, 2018

Revised: October 13, 2018

Accepted: October 27, 2018

Journal compilation © 2019 Trauma Research Center, Shiraz University of Medical Sciences

Case Presentation

A 18-year-old nulliparous woman gravida 1, para 0 with no remarkable medical history, was referred to Fatemieh Hospital Hamadan-Iran, due to labor pain and premature rupture of membrane (PROM). She had the sign of moderate to severe pre-eclampsia and delivered by normal vaginal delivery at 38 weeks of gestation. Following the delivery, she developed right upper quadrant pain, which was constant. The pain was not positional, and there was no nausea and vomiting. She had tachycardia and significant drop in hemoglobin level. Laboratory testing revealed hepatic dysfunction (AST:535 U/L; ALT:1146 U/L) and thrombocytopenia (platelet count: 77×10⁸ per mL), with moderate to severe hemolysis (LDH:1891 U/L; HB:8/8 g/dL).

She was admitted to Intensive care unit (ICU). Ultrasonography revealed intraparenchymal liver hematoma. There wasn't active bleeding and it was confirmed by computed tomography (CT) scan (Figure 1). She was transferred to surgical department and it was planned to treat conservatively. After four days, the patient improved and the pain was resolved. She was discharged and underwent follow-up monitoring. She is now alive and free from disease after a follow-up of 24 months.

Discussion

This case report describes a very rare case of intraparenchymal liver hematoma following HELLP syndrome. Spontaneous hepatic rupture which some time occur during pregnancy is a rare condition and can be fatal. It was first described by Abercrombie in 1844 [6]. Creating hematoma following a ruptured liver should always be considered as a life threatening and important complication of HELP syndrome [5]. The reason for this complication might be due to the mechanical trauma to the intrahepatic vasculature,

and the existing hypertension seems to exacerbate this situation [7]. However, the main pathogenesis of the intrahepatic hematoma and subsequent rupture in such cases is not clearly identified.

There is no specific and characteristic clinical presentation for the intrahepatic hematoma. The condition often presents in these patients as right upper quadrant pain [8]. Because of the rarity of this complication and its variable presentation, a misdiagnosis occurs in most cases and often accidentally discovered at imaging assessments or surgery [9]. The Tennessee Classification System outlined the diagnostic criteria for HELLP as AST $(\geq 70 \text{ U/L})$, platelets < 100×10^{9} /L and hemolysis with increased LDH (>600 U/L) [10]. Ultrasound scan is the quickest means of diagnosis, although computerized tomography is more sensitive [11]. Liver ultrasound should be performed in patients with the diagnosis of HELLP syndrome complaining of right upper quadrant, epigastric, or shoulder tip pain along with in the presence of hemodynamic instability [12]. Abdominal Magnetic resonance imaging (MRI) is a modality used in a less urgent situation or for pregnant patient [13].

The patients with this problems and complications must be treated in tertiary centers for the best recognition and treatment [14]. Therapeutic options in such cases depend on the severity of the problem. The choice of treatment in nonbleeding intraparenchymal hematoma with stable hemodynamic is conservative management [15]. It includes intensive care with infusion of fluid and replacing blood and its products if necessary. But in some cases, surgical interventions such as hepatectomy or even transplantation should be considered [16].

In conclusion, although gestational hepatic hematoma is an uncommon complication of HELLP syndrome, a high index of suspicion should be present in such patients during the treatment period.

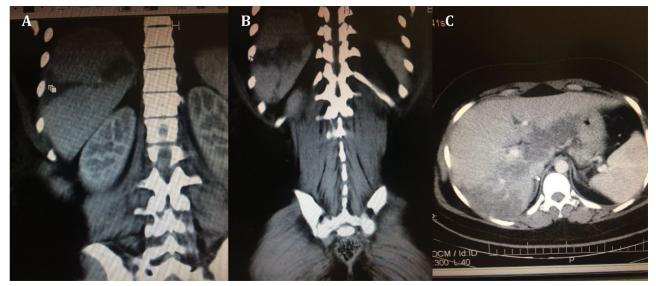

Fig. 1. Abdominal CT-image. A & B: coronal view; C: Plain scan axial view of the lesion: demonstrating an intraparenchymal liver hematoma in the patient.

It is recommended that a multidisciplinary approach be taken to these patients. The complication can be managed without surgery in non-bleeding situations and the patients with stable hemodynamics.

Conflicts of Interest: None declared.

References

- 1. Sheikh RA, Yasmeen S, Pauly MP, Riegler JL. Spontaneous intrahepatic hemorrhage and hepatic rupture in the HELLP syndrome: four cases and a review. *J Clin Gastroenterol.* 1999;**28**(4):323-8.
- Dart BW, Cockerham WT, Torres C, Kipikasa JH, Maxwell RA. A novel use of recombinant factor VIIa in HELLP syndrome associated with spontaneous hepatic rupture and abdominal compartment syndrome. *J Trauma*. 2004;57(1):171-4.
- 3. Boormans EM, Bekedam DJ, Lenters E, Schoonderbeek FJ, Tilanus HW. Spontaneous liver haemorrhage during pregnancy: a rare and life-threatening situation. *Ned Tijdschr Geneeskd*. 2007;**151**(21):1157-62.
- 4. Aldemir M, Bac B, Tacyildiz I, Yagmur Y, Keles C. Spontaneous liver hematoma and a hepatic rupture in HELLP syndrome: report of two cases. *Surg Today*. 2002;**32**(5):450-3.
- 5. Hay JE. Liver disease in pregnancy. *Hepatology*. 2008;47(3):1067-76.
- J. Abercrombie, "Hemorrhage of the liver," London Medical Gazette. 1844;34:792–794.
- 7. Wicke C, Pereira PL, Neeser E,

Flesch I, Rodegerdts EA, Becker HD. Subcapsular liver hematoma in HELLP syndrome: evaluation of diagnostic and therapeutic options—a unicenter study. *American journal* of obstetrics and gynecology. 2004;**190**(1):106-12.

- 8. Araujo AC, Leao MD, Nobrega MH, Bezerra PF, Pereira FV, Dantas EM, et al. Characteristics and treatment of hepatic rupture caused by HELLP syndrome. *Am J Obstet Gynecol.* 2006;**195**(1):129-33.
- **9.** Yamagami T, Kato T, Tanaka O, Hirota T, Nishimura T. Influence of extrahepatic arterial inflow into the posterior segment or caudate lobe of the liver on repeated hepatic arterial infusion chemotherapy. *J Vasc Interv Radiol.* 2005;**16**(4):457-63.
- Haram K, Svendsen E, Abildgaard U. The HELLP syndrome: Clinical issues and management. A Review. BMC Pregnancy Childbirth. 2009;9:8.
- 11. Troja A, Abdou A, Rapp C, Wienand S, Malik E, Raab HR. Management of Spontaneous Hepatic Rupture on Top of HELLP Syndrome: Case Report and Review of the Literature. *Viszeralmedizin.* 2015;**31**(3):205-8

- **12.** Suarez B, Alves K, Senat MV, Fromageot J, Fischer C, Rosenberg P, Ville Y. Abdominal pain and preeclampsia: sonographic findings in the maternal liver. *J Ultrasound Med.* 2002;**21**(10):1077-83.
- Nunes JO, Turner MA, Fulcher AS. Abdominal Imaging Features of HELLP Syndrome: A 10-Year Retrospective Review. AJR Am J Roentgenol. 2005;185(5):1205-10.
- Sanabria-Padrón VH, Hernández-Valencia M, Castañeda-Valladares FE, Aceves-Solano JY. [Conservative treatment of subcapsular hematoma in preeclampsia and HELLP syndrome: a case report]. *Ginecol Obstet Mex.* 2013;81(7):414-9.
- **15.** Lam MTC, Dierking E. Intensive Care Unit issues in eclampsia and HELLP syndrome. *Int J Crit Illn Inj Sci.* 2017:7(3):136-141.
- Henríquez-Villaseca MP, Catalán-Barahona A, Lattus-Olmos J, Vargas-Valdebenito K, Silva-Ruz S. [Ruptured subscapular liver hematoma in context of HELLP syndrome.] *Rev Med Chil.* 2018;146(6):753-761.

Open Access License

All articles published by Bulletin of Emergency And Trauma are fully open access: immediately freely available to read, download and share. Bulletin of Emergency And Trauma articles are published under a Creative Commons license (CC-BY-NC).