Published online 2018 July 29.

Scoliosis in School-Aged Children

Erdem Aktas¹, Ismail Daldal^{2,*} and Alpaslan Senkoylu³

¹Department of Orthopedics and Traumatology, TOBB University, Ankara, Turkey

²Department of Orthopedics and Traumatology, Sakarya University Research and Training Hospital, Sakarya, Turkey
³Department of Orthopedics and Traumatology, Gazi University, Ankara, Turkey

Department of Orthopedics and fraumatology, Gazi Oniversity, Ankara, furkey

^{*} *Corresponding author*: Department of Orthopedics and Traumatology, Sakarya University Research and Training Hospital, Sakarya, Turkey. Tel: +90-2648884000, Fax: +90-2642759192, Email: daldal_ismail@hotmail.com

Received 2018 March 18; Revised 2018 June 18; Accepted 2018 July 23.

Abstract

Context: Scoliosis is a frequent pathology in school aged children that may become a concern for parents and can challenge for practitioners and family doctors. The aim of the study is to make a comprehensive overview concerning scoliosis in school-aged children as well as elucidate red flags and related referral criteria for general practitioners that have to deal with school-aged children in their daily practice.

Evidence Acquisition: This article does not aim to be a systematic review as we have not applied a strict methodology. We conducted a bibliography search limited to MEDLINE and expanded with a search of the publications cited in the selected articles.

Results: The scoliosis research society (SRS) advise on annual examination of all children between the prepubertal period and 14 years of age. American academy of pediatrics (AAP), recommend a screening school children program between 10 to 16 years of age. These societies reported that school scans were necessary and useful for scoliosis, they emphasize on the benefits of receiving an early diagnosis and treatment of spinal deformities; thus, avoiding future surgical interventions.

Conclusions: Early diagnosis of scoliosis and assessment of the risk of curve progression is critical in school aged children. There is still a need for a large cohort study to ensure reliable consequences of school scoliosis screening programs.

Keywords: Scoliosis, Spine Deformity, School-Aged Children, School Screening

1. Context

Idiopathic scoliosis is a coronal plane deformity of the spine exceeding 10° with rotation of unknown etiology. A review of multiple studies reveal that idiopathic scoliosis tend to occur more often in girls with a prevalence of 0.4% - 2.22% versus 0.04% - 0.66% in boys (1, 2). Among children, idiopathic scoliosis is known to be more common in adolescents (10-16 years). Although the frequency of girls to boys is considered to be equal in curves under 10 degrees, the ratio in curves greater than 30 degrees tend to have a 10-fold increase in girls compared to boys. The prevalence decreases as the magnitude of the curve increases. Curves \geq 30 degrees is approximately 0.2%, the percentage decreases to 0.1% as the magnitude of the curve exceeds 40 degrees.

An important finding in a study conducted among 2000 patients examined for spinal abnormalities revealed that under the age of 21 years, scoliosis was the most frequent diagnosis (1439). Scheuermann's kyphosis (163) and spondylolisthesis (154) were the succeeding diagnosis (3).

1.1. Pathophysiology

Although several studies have investigated the pathophysiologic process in idiopathic scoliosis, being up to date has not been able to precisely elucidate the underlying factors in its etiology. Etiology is unclear in more than 80% of cases. Rogala et al., reported 1231 cases of structural scoliosis, in which all cases except for 9 were idiopathic (4).

Although multiple genes influence the evolution, no specific gene has been identified to be responsible of the phenotypic expression. Studies conducted among twins have proven that genetics play an important role, however, it is not only a determinant. Subtle scoliosis can be observed throughout families with a wide range of clinical and radiological variations. Compared to the general population, there is a fifty-time greater risk a child will need treatment throughout his life if both parents have scoliosis (5). This concludes that there is a strong interaction between environmental factors and the genome in modulation that comes up with phenotypic variations. In the first decade, interaction with external environment triggers DNA methylation that leads to epigenetic effects.

Review Article

Copyright © 2018, International Journal of School Health. This is an open-access article distributed under the terms of the Creative Commons Attribution-NonCommercial 4.0 International License (http://creativecommons.org/licenses/by-nc/4.0/) which permits copy and redistribute the material just in noncommercial usages, provided the original work is properly cited.

1.2. Symptoms Associated with Scoliosis - Physical Examination

A vast majority of idiopathic scoliosis patients do not have particular symptoms related with the disease and are mostly pain free. In a multicenter study, 894 adolescent idiopathic scoliosis patients and 31 healthy controls were compared in terms of SRS-22 pain scores. The study revealed no significant difference between the scoliosis group and control group (6). A study carried out on 1743 men in the military (18 – 30 years), without additional spinal pathology, such as lytic or spondylolisthetic lesions, reported a 6.65% prevalence of idiopathic scoliosis. None of the participants experienced scoliosis related symptoms (7).

Among 310 AIS patients, although the prevalence of back pain was found to be moderately high only 1% was reported to have severe pain. A critical hallmark in the study is that none of the measured Cobb angles exceeded 20° (8). A study conducted among 30000 adolescents revealed that, compared to healthy controls, there is up to a 5 times risk of back pain in adolescents with scoliosis. Back pain was found to be significant in particular anatomical regions, especially in the middle right and upper regions of the back (9).

Research has proven that other various factors, such as social-economic status and ethnicity are important determinants over pain. Evaluated by SRS-30, Caucasians have been reported to have more pain compared to East Asians (10, 11). Clark et al., conducted a study on 3184 adolescents at the age of 15. Dual energy X-ray absorptiometry (DEXA) was used for screening. Clinical assessment including pain and function was made at the age of 18 years. They reported that spinal curves $\geq 6^{\circ}$ at the age 15 has further impact on back pain as the adolescent reaches maturity (12).

Although challenging data exits in the literature, the prevalence of back pain and scoliosis reveals that scoliosis cannot be the only underlying reason for lumbar back pain in a majority of adolescents complaining such symptoms. Apart from the diagnose of scoliosis, neurological and psychological status of the child should be evaluated. Interestingly, collected data also suggests a limited positive correlation between pain and Cobb angle (10, 13, 14).

A thorough history and physical examination is mandatory in order to elucidate spinal pathologies that can promote scoliosis. Detailed family history, menstruation, possible pain, and neurologic dysfunctions have to be questioned. Severe pain, neurologic symptoms, sudden rapid progression, direction of curves (left thoracic curves should arise suspicion since a vast majority of thoracic curves are right thoracic curves), and signs of syndromes are red flags and should arise suspicion for secondary causes and require further evaluation with a multidisciplinary approach (15).

2. Screening

Diagnosis of scoliosis during the early period of life has the advantage of taking preventive measures, in particular cases treatment with conservative treatment methods only. Screening for idiopathic scoliosis is an important and feasible tool to reduce surgical interventions and related complications since bracing is found to be effective to prevent curve progression in most cases in the early stages (16).

Several methods are being used for screening: 1. Scoliometer (device used to measure the degree of rotation of the trunk), 2. Adam's forward-bending test, 3. Moire topography, 4. Measurement of rib hump.

Thulbourne et al. described the method to evaluate the contour and shape using humpograms (17). The angle of trunk rotation can be measured using a scoliometer. Moire topography is a biostereometric screening technique used to assess body surface asymmetry by projecting contour lines on a patient's back (18, 19) (Figure 1). In terms of comparing the accuracy of the above mentioned tests, Moire topography was found to be most sensitive with no false-negative results. The most widely used test, Adam's forward bending test, had a high percentage of false-negative results as well as low sensitivity (Figure 2). Compared to Adam's test, the negative predictive values of scoliometer and humpogram and their sensitivity was found to be superior (1, 20).

Apart from these, high-technology methods have been emerged for early and accurate detection of scoliosis in children. Ultrasound real-time linear array scanner, optoelectronic circumferential scanning, and digitization of the spinous processes have all been used with limited success. Despite the traditional methods and these new devices manufactured for screening purposes, there is still no consensus and standardization in school screening methods (21, 22).

In most of the developed countries, screening programs of adolescent idiopathic scoliosis in school age children were initiated. These programs led physicians to detect most of these scoliosis cases. Although there is consensus over the advantage of early detection of scoliosis, the efficacy of school scoliosis screening remains controversial (20,23). Specific factors led to a significant decrease in such

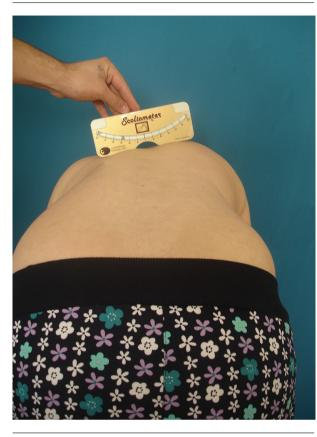

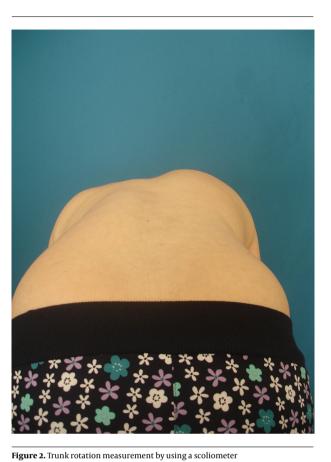

Figure 1. Adam's forward bending test

programs. Among these, excessive cost and over-referral is discussed to be the two major reasons (24, 25).

According to the U.S. preventive services, routine screening of asymptomatic adolescents for scoliosis is unnecessary. Despite this statement, The American academy of orthopedic surgeons and The American academy of pediatrics have recommended the screening of school age children during the adolescence period. Similarly, the orthopedic society of North America encourages early detection, thus, screening for scoliosis during adolescence (26, 27).

Another important concern about these programs are insufficient follow-up. Routine follow-up until sexual maturity, especially in moderate and high-risk patients, may lower the positive predictive value. It should be kept in mind that referred students, even with minor curves, may later progress needing invasive treatment modalities. In a cohort study, among the 2242 screened students, 68 students were evaluated with radiographs; PPV and sensitivity for detecting curves of 20 degrees were reported to be 17.4% and 64.0% (24).

3. Radiographic Evaluation and Additional Tests

Following abnormalities on physical examination and screening tests, radiographic evaluation is mandatory. Standard radiographic evaluation is a standing posteroanterior radiograph. Evaluation consists of measurement of the magnitude of the curve and maturity level of the child using the Risser staging, which is based on the level of fusion of iliac crest apophyses. Further imaging studies, such as magnetic resonance imaging (MRI), is needed when a left thoracic curve and uncommon neurologic findings such as sphincter dysfunction is detected (28).

4. Natural History - Prognosis

Factors that are known to be correlated with the progression of spinal curvature are skeletal immaturity, gender, and Cobb angle (15). Progression of the curve is strongly related with immaturity and magnitude of curve angle. Maturity can be evaluated by Risser classification and Tanner stage. The Risser classification allows physicians to predict the potential of remaining skeletal growth. Maturity is graded from 0 to 5 depending on the level of bony ossification of the iliac crest apophysis starting from anterolateral to posteromedial. A study reported that there is significant negative correlation between risk of curve progression and Risser stage. The onset of the pubertal growth spurt followed by Tanner stage 2 and 3 has the maximum risk of scoliosis progression. Physicians should be aware of the risk during this time interval. In terms of gender, compared to males, risk of curve progression is 10fold in females.

A Cobb angle over 25 degrees is one of the strong predictive factors for risk in curve progression. In addition to the above mentioned major factors, nonfunctional school furniture, inadequate sitting posture for prolong time, overloaded backpacks, and inappropriate footwear should also be taken into account.

Table 1. Major Factors of Curve Progression (The Risk Scale)						
Cobb Angle (Degree)	Potential Growing	Risser	Risser Risk ^a			
10 to 19	Limited	(2 to 4)	Low risk			
10 to 19	High	(0 to1)	Moderate			
20 to 29	Limited	(2 to 4)) Low/moderate			
20 to 29	High	(0 to1)	High			
> 29	Limited	(2 to 4)	High			
> 29	High	(0 to1)	Very high			

 $^{\rm a}$ Low risk = 5- 15%; moderate risk = 15- 40%; high risk = 40- 70%; very high risk = 70- 90%.

5. Treatment

Treatment options for patients with scoliosis are bracing, physical therapy, chiropractic care, biofeedback, electric stimulation, yoga, pilates, acupuncture, and foot orthosis. Among various methods; scoliosis specific exercises and bracing have been advocated to maintain a good balanced flexible spine with no back pain and adequate muscle strength. Only coliosis specific exercises and bracing have been proven to have a significant impact. Compared to the group that received the unsupervised home exercise program, the group that received a total of 8-week program consisting of a weekly supervised spinal stabilization exercise revealed favorable results in terms of pain. Among these, bracing is the most commonly used option and has been proved to be beneficial and effective in controlling curve progression (29, 30). In a study conducted by Nachemson et al., patients were evaluated in three different groups based on their treatment method. There was no significant difference between the electrical stimulation and observed groups, whereas treatment by brace had the highest success rate. A related study demonstrated that bracing had a high success rate (74%) at controlling curve progression (31, 32). The effectiveness of bracing on curve progression was supported by another study reporting that at skeletal maturity, 72% of patients that were braced had curves less than 50 degrees.

A cohort study reported that 72% of braced patients had curves \leq 50° at skeletal maturity, compared to 48% of corresponding patients who were not braced (33).

Based on the evidence provided from multiple studies, treatment with orthosis should be continued until Risser 4 - 5. It is mandatory to inform patients that bracing does not correct the curvature, however, it has a proven effect in controlling the progression of spinal curvature.

Current consensus for surgery is that it should be preferred in patients with remaining growth potential and Cobb angle \geq 40 degrees. Although surgery alone is effective in the correction of the degree of spinal curves, there is insufficient data to prove that decrease in pain is correlated with the amount of correction achieved (34, 35).

The risk of surgery and the rate of neurologic injury have nowadays decreased impressively to 1/7000 procedures by using a spinal cord monitoring technology that consists of recording somatosensory and motor-evoked potentials.

6. Conclusions

There is still a need for a large cohort study to ensure reliable consequences of school scoliosis screening programs. Early diagnosis of scoliosis and assessment of the risk of curve progression is critical in school aged children. Although most patients with low risk criteria for curve progression and without any accompanying neuromuscular or genetic pathology can be observed until maturity, neglected curves that have high risk of progression with continued growth remaining are inevitable to undergo bracing and complex surgical procedures.

Table 2. Treatment of Adolescent Idiopathic Scoliosis						
Curve Magnitute (Degree)	Risser	Х-гау	Treatment	Refer		
10 to 19	0 to 1	Every 6 months	Observe	No		
10 to 19	2 to 4	Every 6 months	Observe	No		
20 to 29	0 to 1	Every 6 months	Brace > 25 degrees	Refer		
20 to 29	2 to 4	Every 6 months	Observe or brace	Refer		
29 to 40	0 to 1	Refer	Brace	Refer		
29 to 40	2 to 4	Refer	Brace	Refer		
> 40	0 to 4	Refer	Surgery ^a	Refer		

^a Surgery can be delayed If the patient is Risser grade 4.

References

- 1. Wong HK, Hui JH, Rajan U, Chia HP. Idiopathic scoliosis in Singapore schoolchildren: a prevalence study 15 years into the screening program. Spine (Phila Pa 1976). 2005;30(10):1188-96. [PubMed: 15897834].
- 2. Stirling AJ, Howel D, Millner PA, Sadiq S, Sharples D, Dickson RA. Lateonset idiopathic scoliosis in children six to fourteen years old. A crosssectional prevalence study. J Bone Joint Surg Am. 1996;78(9):1330-6. [PubMed: 8816647].
- 3. Dimar Jr 2nd, Glassman SD, Carreon LY. Juvenile degenerative disc disease: a report of 76 cases identified by magnetic resonance imaging. Spine J. 2007;7(3):332-7. doi: 10.1016/j.spinee.2006.03.008. [PubMed: 17482117].
- 4. Perez V. The Influence of school furniture and backpack in muscle-skeletal disorders in children and adolescents [Dissertation]. Florianopolis: Federal University of Santa Catarina; 2002.
- 5. Patias P, Grivas TB, Kaspiris A, Aggouris C, Drakoutos E. A review of the trunk surface metrics used as Scoliosis and other deformities evaluation indices. Scoliosis. 2010;5:12. doi: 10.1186/1748-7161-5-12. [PubMed: 20584340]. [PubMed Central: PMC2906414].
- 6. Lonner B, Yoo A, Terran JS, Sponseller P, Samdani A, Betz R, et al. Effect of spinal deformity on adolescent quality of life: comparison of operative scheuermann kyphosis, adolescent idiopathic scoliosis, and normal controls. Spine (Phila Pa 1976). 2013;38(12):1049-55. doi: 10.1097/BRS.0b013e3182893c01. [PubMed: 23370683].
- 7. Libson E, Bloom RA, Shapiro Y. Scoliosis in young men with spondylolysis or spondylolisthesis. A comparative study in symptomatic and asymptomatic subjects. Spine (Phila Pa 1976). 1984;9(5):445-7. [PubMed: 6495008].
- 8. Theroux J, Le May S, Fortin C, Labelle H. Prevalence and management of back pain in adolescent idiopathic scoliosis patients: A retrospective study. Pain Res Manag. 2015;20(3):153-7. [PubMed: 25831076]. [PubMed Central: PMC4447159].
- 9. Sato T, Hirano T, Ito T, Morita O, Kikuchi R, Endo N, et al. Back pain in adolescents with idiopathic scoliosis: epidemiological study for 43,630 pupils in Niigata City, Japan. Eur Spine J. 2011;20(2):274-9. doi: 10.1007/s00586-010-1657-6. [PubMed: 21165657]. [PubMed Central: PMC3030705].
- 10. Morse LJ, Kawakami N, Lenke LG, Sucato DJ, Sanders JO, Diab M. Culture and ethnicity influence outcomes of the Scoliosis Research Society Instrument in adolescent idiopathic scoliosis. Spine (Phila Pa 1976). 2012;37(12):1072-6. doi: 10.1097/BRS.0b013e31823ed962. [PubMed: 22076648].
- 11. Watanabe K, Lenke LG, Bridwell KH, Hasegawa K, Hirano T, Endo N. et al. Cross-cultural comparison of the Scoliosis Research Society Outcomes Instrument between American and Japanese idio-

pathic scoliosis patients: are there differences? Spine (Phila Pa 1976). 2007;**32**(24):2711-4. doi: 10.1097/BRS.0b013e31815a7ef0. [PubMed: 18007249].

- 12. Clark EM, Tobias JH, Fairbank J. The Impact of Small Spinal Curves in Adolescents Who Have Not Presented to Secondary Care: A Population-Based Cohort Study. Spine (Phila Pa 1976). 2016;41(10):E611-7. doi: 10.1097/BRS.00000000001330. [PubMed: 26583476]. [PubMed Central: PMC4959823].
- 13. Pellegrino LN, Avanzi O. Prospective evaluation of quality of life in adolescent idiopathic scoliosis before and after surgery. J Spinal Disord Tech. 2014;27(8):409-14. doi: 10.1097/BSD.0b013e3182797a5e. [PubMed: 23096129].
- 14. Weiss HR, Goodall D. The treatment of adolescent idiopathic scoliosis (AIS) according to present evidence. A systematic review. Eur J Phys Rehabil Med. 2008;44(2):177-93. [PubMed: 18418338].
- 15. Miller NH. Cause and natural history of adolescent idiopathic scoliosis. Orthop Clin North Am. 1999;30(3):343-52. vii. [PubMed: 10393760].
- 16. Katz DE, Herring JA, Browne RH, Kelly DM, Birch JG. Brace wear control of curve progression in adolescent idiopathic scoliosis. J Bone Joint Surg Am. 2010;92(6):1343-52. doi: 10.2106/JBJS.I.01142. [PubMed: 20516309].
- 17. Burwell RG, James NJ, Johnson F, Webb JK, Wilson YG. Standardised trunk asymmetry scores. A study of back contour in healthy school children. J Bone Joint Surg Br. 1983;65(4):452-63. [PubMed: 6874719].
- 18. Adair IV, Van Wijk MC, Armstrong GW. Moire topography in scoliosis screening. Clin Orthop Relat Res. 1977;(129):165-71. [PubMed: 608270].
- 19. Daruwalla JS, Balasubramaniam P. Moire topography in scoliosis. Its accuracy in detecting the site and size of the curve. J Bone Joint Surg Br. 1985;67(2):211-3. [PubMed: 3980527].
- 20. Karachalios T, Roidis N, Papagelopoulos PJ, Karachalios GG. The efficacy of school screening for scoliosis. Orthopedics. 2000;23(4):386-91. quiz 392-3. [PubMed: 10791591].
- 21. Zhang GP, Li ZR, Wei XR, Cao YL, Cui QL. Screening for scoliosis among school children in Beijing. Chin Med J (Engl). 1988;101(2):151-4. [PubMed: 3136984].
- 22. Yawn BP, Yawn RA. The estimated cost of school scoliosis screening. Spine (Phila Pa 1976). 2000;25(18):2387-91. [PubMed: 10984793].
- 23. Richards BS, Vitale MG. Screening for idiopathic scoliosis in adolescents. An information statement. J Bone Joint Surg Am. 2008;90(1):195-8. doi: 10.2106/JBJS.G.01276. [PubMed: 18171974].
- 24. Yawn BP, Yawn RA, Hodge D, Kurland M, Shaughnessy WJ, Ilstrup D, et al. A population-based study of school scoliosis screening. JAMA. 1999;282(15):1427-32. [PubMed: 10535432].
- 25. Karachalios T, Sofianos J, Roidis N, Sapkas G, Korres D, Nikolopoulos K. Ten-year follow-up evaluation of a school screening program for scol-

iosis. Is the forward-bending test an accurate diagnostic criterion for the screening of scoliosis? *Spine (Phila Pa 1976)*. 1999;**24**(22):2318–24. [PubMed: 10586455].

- [No authors listed] . Screening for adolescent idiopathic scoliosis. Policy statement. US Preventive Services Task Force. JAMA. 1993;269(20):2664-6. [PubMed: 8487451].
- Grivas TB, Wade MH, Negrini S, O'Brien JP, Maruyama T, Hawes MC, et al. SOSORT consensus paper: school screening for scoliosis. Where are we today? *Scoliosis*. 2007;2:17. doi: 10.1186/1748-7161-2-17. [PubMed: 18039374]. [PubMed Central: PMC2228277].
- Oestreich AE, Young LW, Poussaint TY. Scoliosis circa 2000: radiologic imaging perspective. II. Treatment and follow-up. *Skeletal Radiol*. 1998;**27**(12):651–6. [PubMed: 9921925].
- 29. Roach JW. Adolescent idiopathic scoliosis. Orthop Clin North Am. 1999;**30**(3):353-65. vii-viii. [PubMed: 10393761].
- Little DG, Song KM, Katz D, Herring JA. Relationship of peak height velocity to other maturity indicators in idiopathic scoliosis in girls. J Bone Joint Surg Am. 2000;82(5):685–93. [PubMed: 10819279].
- 31. Zapata KA, Wang-Price SS, Sucato DJ, Thompson M, Trudelle-

Jackson E, Lovelace-Chandler V. Spinal Stabilization Exercise Effectiveness for Low Back Pain in Adolescent Idiopathic Scoliosis: A Randomized Trial. *Pediatr Phys Ther.* 2015;**27**(4):396–402. doi: 10.1097/PEP.00000000000174. [PubMed: 26397085].

- Nachemson AL, Peterson LE. Effectiveness of treatment with a brace in girls who have adolescent idiopathic scoliosis. A prospective, controlled study based on data from the Brace Study of the Scoliosis Research Society. J Bone Joint Surg Am. 1995;77(6):815–22. [PubMed: 7782353].
- 33. Fong DYT, Cheung KMC, Wong Y, Cheung WY, Fu IC, Kuong EE, et al. Is there a better alternative to a randomized control design for assessing the efficacy and effectiveness of bracing in AIS? 46th Annual Meeting Scoliosis Research Society. Louisville. 2011.
- Hawes MC, O'Brien JP. A century of spine surgery: what can patients expect? *Disabil Rehabil.* 2008;**30**(10):808-17. doi: 10.1080/09638280801889972. [PubMed: 18432439].
- Reamy BV, Slakey JB. Adolescent idiopathic scoliosis: review and current concepts. Am Fam Physician. 2001;64(1):111–6. [PubMed: 11456428].