

Functional Outcome of Resection versus Reconstruction in Mason II-III Radial Head Fractures; A Short-Term Prospective Study

Pradeep Kumar Meena¹*, Sahil Gaba¹, Sandesh Bobade¹, Rajendra Verma¹, Amrut Borade¹, Jayesh Sonaje¹, Ankit Chouhan¹

¹Department of Orthopedics, S.M.S. Hospital, Jaipur, India

*Corresponding author: Pradeep Kumar Meena Address: Department of Orthopedics, S.M.S. Hospital, Jaipur, India. e-mail: dr.pradsms@gmail.com Received: March 10, 2017 Revised: September 19, 2017 Accepted: September 25, 2017

ABSTRACT

Objective: To compare the short-term functional outcome between resection and reconstruction in Mason Type II and Type III radial head fractures using Broberg and Morrey score.

Methods: A prospective cohort study was conducted in the Department of Orthopedic Surgery of SMS Medical College and attached Hospitals. A total of 29 patients (15 in resection group, 14 in reconstruction group) between the age group of 20-60 years with Mason Type II and Type III fresh closed radial head fractures were included in the study. The functional outcome including the range of motion, extension lag and Broberg Morrey score were determined and compared between two groups.

Results: The mean age of resection group was 44.5 ± 6.6 years and mean age of reconstruction group was 37.1 ± 6.2 years. The baseline characteristics . At 12-months follow-up, in Mason type II fracture, radial head reconstruction group with mean extension lag of 9.4 ± 4.1 and mean Broberg Morrey score of 94.9 ± 5.1 showed better results compared to radial head resection group with mean extension lag of 15.7 ± 4.1 (p=0.022) and mean Broberg Morrey score of 88.3 ± 5.1 (p=0.045) respectively. In Mason type III fractures, radial head resection with mean supination of 79.4 ± 4.7 , mean pronation of 74.4 ± 4.1 and mean Broberg Morrey score of 89.8 ± 6 showed better results when compared with radial head reconstruction group with mean supination of 64.2 ± 4 (p=0.001), mean pronation of 59.2 ± 8.4 (p=0.003) and mean Broberg Morrey score of 81.9 ± 5 (p=0.031).

Conclusion: The procedure suggested in Mason type II, is reconstruction of radial head. In Mason type III due to difficulty in achieving anatomical reduction results were not good with reconstruction when compared with resection. We recommend radial head excision in Mason type III fractures where anatomical and stable fixation is not possible.

Keywords: Radial head; Resection; Reconstruction; Functional outcome; Broberg Morrey score.

Meena PK, Gaba S, Bobade S, Verma R, Borade A, Sonaje J, Chouhan A. Functional Outcome of Resection versus Reconstruction in Mason II-III Radial Head Fractures; A Short-Term Prospective Study. *Bull Emerg Trauma*. 2017;5(4):266-272. doi: 10.18869/acadpub.beat.5.4.453.

Please cite this paper as:

Introduction

ecause of increased recognition of the issues after Bradial head excision, the consensus is shifting towards preservation of radial head if technically feasible [1]. Although previous guidelines suggested that Mason type II fractures with the fracture fragment involving more than 25% of radial head were best treated by reduction and fixation [2], indications for fixation have evolved [3] and opinions differ as to the best method of fixation [3]. Management of Mason type III fractures is equally controversial, with management options including conservative management, simple excision [4], prosthetic implant replacement [5, 6], and open reduction and internal fixation [2]. Resection of radial head fracture is a very attractive option because of its ease, shorter duration of surgery, and absence of any implant related complications. But more and more surgeons are now opting for osteosynthesis, especially for Mason type III fractures, due to the availability of newer implants and understanding of biomechanics. Due to the complexity and comminution of some Mason type III injuries, we hypothesized that difficult Mason III injuries might be better managed with resection rather than reconstruction.

In this prospective study, the functional outcome of the surgical resection and reconstruction of Mason II and Mason III radial head fractures was compared using Broberg and Morrey Scoring system [7]. The aim of this study was to identify the best treatment method among two commonly used modalities of treatment: radial head resection and radial head reconstruction (osteosynthesis).

Materials and Methods

Study Population

This was a prospective cohort study being conducted in the Department of Orthopedic Surgery of SMS Medical College and attached Hospitals during October 2010 to January 2013. A total of 31 patients with Mason Type II and III radial head fractures, who fullfilled inclusion criteria were included. A total of 16 patients had undergone radial head resection and 15 underwent radial head reconstruction. Inclusion criteria were age between 18 to 60 years, Mason type II and III fractures, acute injury (presented within 48 hours of injury), patient consenting for inclusion in study. One patient in each group was lost during follow-up, hence final results were calculated for 15 patients in resection group and 14 patients in reconstruction group. Informed consent was obtained from all individual participants included in the study. Patients having associated ipsilateral upper limb fracture, polytrauma patients and soft tissue infection at fracture site were excluded from study. The study protocol was approved by the institutional review board (IRB) of the SMS Medical College. Study Protocol

Detailed history and examination was done to identify any associated injuries. Radiographs obtained included true anteroposterior, true lateral and radiocapitellar view (if necessary) in maximum possible supination and pronation for better visualization of fracture pattern. CT-scan with 3D reconstruction was reserved for cases where it was difficult to visualize fracture fragments in radiographs. The minimum follow-up was one year.

Surgical Technique

The patients were given regional anesthesia with supraclavicular block unless contraindicated, in such cases general anesthesia was used. Supine position was used with ipsilateral upper limb draped free. The shoulder was abducted, elbow extended, and the forearm pronated on the hand table. Pneumatic tourniquet at adequate pressure was used. Using standard Kocher approach, skin incision was placed beginning at the lateral humeral epicondyle extending obliquely across the radial head, ending at the posterior border of the ulna. Fascia between the anconeus muscle and the extensor carpi ulnaris muscle was split and identified followed by developing the interval the two muscles to reach to the underlying capsule of the radiohumeral joint. To aid exposure, part of the superior anconeus was detached from the lateral epicondyle of the humerus in some cases. Forearm was pronated to roll the radial nerve and its posterior interosseous branch to a more anterior position. Posterolateral aspect of the capsule was incised and all necessary precautions were taken care to protect posterior interosseous nerve.

In resection group, for resection of comminuted fragments of the radial head, all fragments were removed and thorough irrigation of the elbow joint was done. Using a high-speed burr, stump of the proximal radius was smoothened off. Purse-string closure of capsular remnants and annular ligament around the stump of the proximal radius was done to increase stability.

In reconstruction group, in Mason type II fractures, fragments having good soft-tissue attachments were maintained. Reduction of the fracture and internal fixation with a Kirschner-wire (K-wire) or screw using lag technique was done. Two screws were used if the size of the fragment was large and screw heads were countersunk beneath the articular surface. In Mason III comminuted fractures, free fragments were retrieved out of the wound and assembled externally on table to form one fragment. If a portion of the radial head was attached to the shaft, the assembled fragment was fixed to it with screw. If the entire head was comminuted and no part of head was attached to the shaft, the entire head was reconstructed externally on table and the fixed with wires/screws to radius shaft. Construct was examined before closure to determine its stability and the safe range of motion. Thorough irrigation was done and wound was closed in layers.

Outcome Measures

At final follow-up, range of motion (Flexion-Extension and Supination-Pronation) and extension lag were recorded. Broberg Morrey scoring system for elbow function was used, which consists of four variables – Range of motion, Stability, Pain and Strength.

Statistical Analysis

The data were analyzed using Microsoft Excel, statistical package for social sciences (SPSS Inc., Chicago, Illinois, USA) version 20 (IBM). Descriptive statistics (mean, standard deviation and proportions) were used to summarize the study variables. The 95% confidence intervals (CI) for difference of mean were used. Chi-square test was used to observe an association between the qualitative study and outcome variables. Unpaired t-test was used for analysis of quantitative data. A two-sided p-value of less than 0.05 was considered statistically significant.

Results

Overall we included 15 patients in resection and 14 patients in reconstruction group. The demographic and baseline characteristics of the two study groups

are summarized in Table 1. The mean elbow flexion in resection group was 101.3 ± 5 degrees (range – 90 to 130 degrees) and in reconstruction group was 97.1±8 degrees (range -100 to 130 degrees) (p=0.36). The mean extension lag in resection group was 13.7±3 degrees (range -0 to 30 degrees) and in reconstruction group was 13.2±4 degrees (range - 0 to 25 degrees) (p=0.86). The mean period of immobilization was 12.1 ± 3 days in resection group and in 18.3 ± 5 days in reconstruction group (p=0.0393). The average score at final follow up in resection and reconstruction groups was 87.8±3 (range- 79 to 99), and 89.6±5 (range 76 to 98.5) respectively (p=0.5). In Mason type II fractures, radial head reconstruction group with mean extension lag of 9.4±4 degrees and mean Broberg Morrey score of 94.9±5 showed better results compared to radial head resection group with mean extension lag of 15.7 ± 4 degrees (p=0.022) mean Broberg Morrey score of 88.3 ± 5 (p=0.045) respectively. In Mason type III fractures, radial head resection with mean supination of 79.4 ± 4.7 degrees, mean pronation of 74.4 \pm 4 degrees and mean Broberg Morrey score 89.8±6 showed better results when compared with radial head reconstruction group with mean supination of 64.2 ± 4 (*p*<0.001), mean pronation of 59.2 \pm 8.4 (p=0.003) and mean Broberg Morrey score 81.9 ± 5 (p=0.031). Tables 2 and 3 summarize and compare the outcomes in Mason II

Table 1. The baseline characteristics and outcome measures of 29 patients with Mason II-III radial head fractures undergoing resection (A) or reconstruction (B).

	Group A (n=15)	Group B (n=14)	<i>p</i> -value
Age (years)	44.5±6.6	37.1±6.2	0.089
Gender			
Men (%)	10 (66.6%)	11 (78.5%)	0.763
Women (%)	5 (33.4%)	3 (21.5%)	
Mechanism of injury			
Road-traffic accident (%)	8 (53.3%)	8 (57.2%)	0.836
Fall (%)	7 (46.7%)	6 (42.8%)	
Fracture type			
Mason II (%)	7 (46.7%)	8 (57.2%)	0.847
Mason III (%)	8 (53.3%)	6 (42.8%)	
Laterality			
Left (%)	10 (66.6%)	6 (42.8%)	0.360
Right (%)	5 (33.4%)	8 (57.2%)	
Associated injuries	4 (26.6%)	3 (21.4%)	0.742
Femur neck fracture (%)	1 (6.66%)	0 (0.0%)	
Ankle fracture (%)	1 (6.66%)	0 (0.0%)	
Acetabulum fracture (%)	1 (6.66%)	0 (0.0%)	
Tibial fracture (%)	0 (0.0%)	2 (14.3%)	
Chest injury (%)	1 (6.66%)	1 (7.1%)	
Period of immobilization	12.1±3	18.3±5	0.039
Extension lag	13.7±3	13.2±4	0.861
Flexion Arc	101.3±5	97.1±8	0.362
Supination	77.3±3	71.1±4	0.019
Pronation	74.3±3	67.9±6	0.049
Strength	16.3±2	18.5±1.7	0.081
Pain	32.2±2	33±1.9	0.532
Stability	4.6±0.28	5±0	0.008
Broberg Morrey Score	87.8±3	89.6±5	0.500

Table 2. The functional outcomes of 15 patients with Mason II radial head fractures undergoing resection (A) or reconstruction (B).

	Group A (n=7)	Group B (n=8)	<i>p</i> -value
Period of immobilization	11.3±5	14.4±7	0.430
Extension lag	15.7±4	9.4±4	0.022
Flexion Arc	98.6±6	105.6±7.2	0.092
Supination	75±4.6	76.3±4.3	0.640
Pronation	74.3±5.6	76.9±5.4	0.440
Strength	17±3.5	19.1±2	0.230
Pain	33±3.2	35±0	0.170
Stability	4.7±0.45	5±0	0.170
Broberg Morrey Score	88.3±5	94.9±5	0.045

Table 3. The functional outcomes of 14 patients with Mason III radial head fractures undergoing resection (A) or reconstruction (B).

	Group A (n=7)	Group B (n=8)	<i>p</i> -value
Period of immobilization	12.8±4	23.5±7.8	0.015
Extension lag	11.9±5.8	18.3±7.2	0.110
Flexion Arc	92.1±28.5	85.8±13.8	0.640
Supination	79.4±4.7	64.2±4	< 0.001
Pronation	74.4±4	59.2±8.4	0.003
Strength	15.6±3	17.7±3.8	0.320
Pain	31.5±3.1	30.3±3.8	0.570
Stability	4.5±0.45	5±0	0.033
Broberg Morrey Score	89.8±6	81.9±5	0.031

and III fractures.

In resection group, 3 patients had complication in the form of posterior interosseous nerve paresis, infection (superficial infection in 2 cases) and 1 patient in reconstruction group in the form of superficial infection. The patient having posterior interosseous nerve palsy resulted due to handling during surgery and excising radial head more distally due to close relation of posterior interosseous nerve with radial neck. It recovered in three weeks' time. Passive finger movements were promoted to prevent stiffness. All infections were superficial which subsided after regular dressing and a course of culture specific antibiotics. No incision and drainage was required. The causative organism was gram positive Staphylococcus aureus in all cases. Infection resolved within a week in both patients.

Discussion

Fractures of the radial head are among the most common elbow fractures in adults [8] and accounts for 15% to 45% of injuries around elbow joint [9, 10]. Since 1954, when Mason [11] first provided classification of radial head fractures, the management is still controversial. In earlier times due to lack of fixation techniques, resection was considered as gold standard for type II and type III fractures of the radial head. Mason suggested that 'If in doubt, resect' [11]. In 1962, Johnston mentioned radial head as an important lateral column stabilizer and was in favor of preserving radial head if feasible [8]. With current advances and better understanding of elbow biomechanics and with the advent of new implants, osteosynthesis is emerging as the

www.beat-journal.com

technique of choice [2]. Our results with Mason type II showed that reconstruction has better results than resection. This is also supported by results of Bunker and Newman [12], and Pearce and Gallannaugh [13]. In the case of Mason type III fractures, resection of the radial head has been the traditional treatment. However, recent studies recommend that osteosynthesis should be attempted [14-16]. It also advised against performing an immediate resection of the radial head since this could cause a proximal migration of the radius, elbow instability. Our study showed that although strength and stability were good after reconstruction of Mason III fractures, the elbow range of movement was decreased. This lead to more disability when compared with patients with radial head resection. We favor resection over reconstruction in severely comminuted radial head fractures where anatomical fixation cannot be achieved. This is in accordance with multiple studies which concluded that resection of radial head provided satisfactory pain relief and functional range of motion [17-23]. In our study 80% patients returned to their previous occupation regardless of procedure done. Average immobilization period was comparatively longer than 8 days (in resection) and 2 days (in reconstruction) in study by Ikeda et al., [24]. Period of immobilization in reconstruction group depended on the implant used, the strength of fixation, the fracture pattern and the degree of comminution. Extension lag seen was comparable in resection group but higher in reconstruction group when compared with average 15.5 degrees (resection group) and 7.1 degrees (reconstruction group) in study done by Masayoshi Ikeda et al., [24]. Full range of flexion arc was achieved in our study in patients who were cooperative and willing for aggressive rehabilitation. The average score was better in resection group but poor in reconstruction group in Mason III fractures when compared with 81.4 (resection group) and 90.7 (reconstruction group) in study by Ikeda et al., [24]. Comparative poor result in reconstruction group is attributed to longer immobilization period and difficulty in achieving anatomical fixation in Mason type III fractures which were similar to results achieved by Radin and Riseborough [25] and Ring et al., [26]. Figures 1A, 1B show pre-operative radiograph and CT scan of a case managed with resection. Figure 1C shows pre-operative radiograph of a case managed with reconstruction. Figure 2A and 2B show postoperative radiographs of the cases. Figures 3A and 3B show clinical picture (intra-operative) and one year follow-up radiograph of a case managed with reconstruction.

We note some limitation to our study. Minimum follow-up in our study was 12 months (range 12-18 months), thus long term complications like elbow arthritis, tardy ulnar nerve palsy, proximal migration were difficult to comment on in our study. Relatively longer immobilization was done in patients of reconstruction group in Mason III to promote fracture healing which might have led to relatively low functional score. Reconstruction of radial head was done using various implants which was decided intraoperatively by chief surgeon depending on pattern of fracture which may have caused bias. Mini plate could not be used because of its poor availability which we think could have aided in early rehabilitation in Mason III and therefore better results. Also, the sample size in our study was low and a power analysis was not done.

In conclusion, the procedure suggested in Mason type II is reconstruction of radial head. In Mason type III due to difficulty in achieving anatomical reduction results were not good with reconstruction when compared with resection. We recommend radial head excision in Mason type III fractures where anatomical and stable fixation is not possible. The main aim of treatment in radial head fracture should be to choose a surgical procedure which will provide earlier rehabilitation, pain-free full range of motion at elbow along with good strength and stability. Long term studies with more subjects may be required to reach to a definitive conclusion.

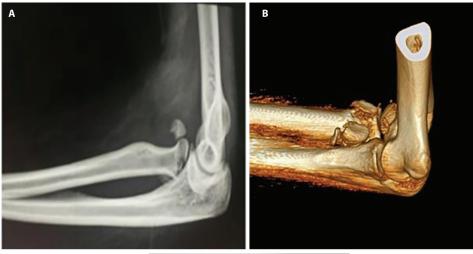

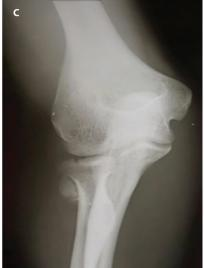

Fig. 1. Preoperative lateral radiograph of a patient with Mason III fracture (A); 3D-reconstructed CT-scan of Mason III injury showing comminution (B); preoperative anteroposterior view of a Mason II fracture (C).

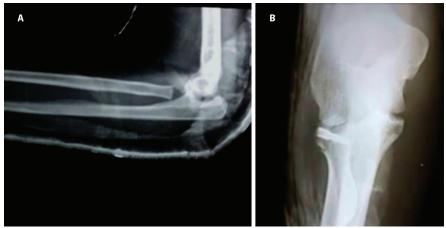

Fig. 2. Postoperative radiography of Mason III fracture managed with resection (A); postoperative radiograph of Mason II fracture managed with reconstruction with screws (B).

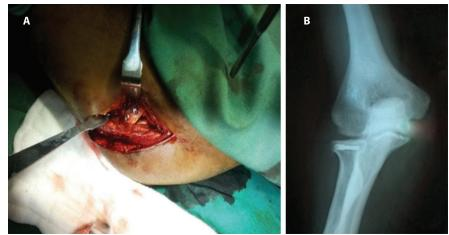

Fig. 3. Intra-operative picture demonstrating the Mason II fracture reconstructed with screws (A); the anteroposterior radiography of Mason II fracture in 1-year follow-up (B).

Ethical approval

All procedures performed in studies involving human participants were in accordance with the ethical standards of the institutional and/or national research committee and with the 1964 Helsinki declaration and its later amendments or comparable ethical standards.

Conflicts of Interest: None declared.

References

- 1. Sowa DT, Hotchkiss RN, Weiland AJ. Symptomatic proximal translation of the radius following radial head resection. *Clin Orthop Relat Res.* 1995;(317):106-13.
- Müller ME, Allgöwer M. Manual of internal fixation: techniques recommended by the AO-ASIF group: Springer Science & Business Media; 1991.
- **3.** Rosenblatt Y, Athwal GS, Faber KJ. Current recommendations for the treatment of radial head fractures. *Orthop Clin North Am.* 2008;**39**(2):173-85, vi.
- 4. Bakalim G. Fractures of radial head and their treatment. *Acta Orthopaedica Scandinavica*. 1970;41(3):320-31.

- Galindo Martens E, Fernández Domingo A, Sainz Lozano FJ, Sánchez Moreno J. Indicaciones y resultados quirúrgicos de las fracturas de la cabeza radial. *Rev Esp Cir Ortopédica Traumatol.* 2006;50(1):14–21.
- 6. Kaas L, Jupiter JB, van Dijk CN, Eygendaal D. Management of radial head fractures: current concepts. *Shoulder & Elbow.* 2011;**3**(1):34-40.
- Broberg MA, Morrey BF. Results of delayed excision of the radial head after fracture. *J Bone Joint Surg Am*. 1986;68(5):669-74.
- Johnston GW. A follow-up of one hundred cases of fracture of the head of the radius with a review of the literature. *Ulster Med J.* 1962;**31**:51-6.
 Longs SG. Erasturge of the Head

9. Jones SG. Fractures of the Head

and Neck of Radius—Separation of Upper Radial Epiphysis. *New England Journal of Medicine*. 1935;**212**(20):914-7.

- Murray R. Fractures of the head and neck of the radius. *British Journal of Surgery*. 1940;28(109):106-18.
- Mason ML. Some observations on fractures of the head of the radius with a review of one hundred cases. Br J Surg. 1954;42(172):123-32.
- **12.** Bunker TD, Newman JH. The Herbert differential pitch bone screw in displaced radial head fractures. *Injury.* 1985;**16**(9):621-4.
- **13.** Pearce MS, Gallannaugh SC. Mason type II radial head fractures fixed with Herbert bone screws. *J R Soc Med.* 1996;**89**(6):340P-4P.

- 14. Koslowsky TC, Mader K, Dargel J, Koebke J, Hellmich M, Pennig D. Reconstruction of a Mason type-III fracture of the radial head using four different fixation techniques. An experimental study. J Bone Joint Surg Br. 2007;89(11):1545-50.
- 15. Burkhart KJ, Mueller LP, Krezdorn D, Appelmann P, Prommersberger KJ, Sternstein W, et al. Stability of radial head and neck fractures: a biomechanical study of six fixation constructs with consideration of three locking plates. *J Hand Surg Am.* 2007;32(10):1569-75.
- 16. Nalbantoglu U, Kocaoglu B, Gereli A, Aktas S, Guven O. Open reduction and internal fixation of Mason type III radial head fractures with and without an associated elbow dislocation. J Hand Surg Am. 2007;32(10):1560-8.
- Yalcinkaya M, Bagatur AE, Erdogan S, Zorer G. Resection arthroplasty for Mason type III radial head fractures yield good clinical but poor radiological results in the long term. *Orthopedics*. 2013;36(11):e1358-64.

- Herbertsson P, Josefsson PO, Hasserius R, Karlsson C, Besjakov J, Karlsson M. Uncomplicated Mason type-II and III fractures of the radial head and neck in adults. A long-term follow-up study. *J Bone Joint Surg Am.* 2004;86-A(3):569-74.
- 19. Iftimie PP, Calmet Garcia J, de Loyola Garcia Forcada I, Gonzalez Pedrouzo JE, Gine Goma J. Resection arthroplasty for radial head fractures: Long-term follow-up. *J Shoulder Elbow Surg.* 2011;20(1):45-50.
- **20.** Faldini C, Nanni M, Leonetti D, Capra P, Bonomo M, Persiani V, et al. Early radial head excision for displaced and comminuted radial head fractures: considerations and concerns at longterm follow-up. *J Orthop Trauma*. 2012;**26**(4):236-40.
- **21.** Leppilahti J, Jalovaara P. Early excision of the radial head for fracture. *Int Orthop.* 2000;**24**(3):160-2.
- 22. Antuna SA, Sanchez-Marquez JM, Barco R. Long-term results of radial head resection following isolated radial head fractures in patients

younger than forty years old. *J Bone Joint Surg Am.* 2010;**92**(3):558-66.

- 23. Herbertsson P, Josefsson PO, Hasserius R, Besjakov J, Nyqvist F, Karlsson MK. Fractures of the radial head and neck treated with radial head excision. *J Bone Joint Surg Am*. 2004;86-A(9):1925-30.
- 24. Ikeda M, Sugiyama K, Kang C, Takagaki T, Oka Y. Comminuted fractures of the radial head. Comparison of resection and internal fixation. J Bone Joint Surg Am. 2005;87(1):76-84.
- **25.** Radin EL, Riseborough EJ. Fractures of the radial head. A review of eighty-eight cases and analysis of the indications for excision of the radial head and non-operative treatment. *J Bone Joint Surg Am.* 1966;**48**(6):1055-64.
- **26.** Ring D, Jupiter JB, Zilberfarb J. Posterior dislocation of the elbow with fractures of the radial head and coronoid. *J Bone Joint Surg Am.* 2002;**84-A**(4):547-51.