# A Case of Thymoma with Multiple Autoimmune Presentations

Seyyed Mohammad Ali Ghayumi

Internal Medicine Department, Nemazee Hospital, Shiraz University of Medical Scienses, Shiraz, Iran.

## CASE

A 40 year old female presented with a history of cough for 1.5 years and diarrhea for 5 days. She further had a history of pinkish discoloration of skin and red-crusted papules on the anterior and posterior parts of the trunk. Chest X-ray and chest CT-Scan revealed focal nodular densities in lung besides an anterior mediastinal mass. The mediastinal mass was surgically removed and the pathologic diagnosis was a lymphocytic type of thymoma (Fig. 1). Laboratory data showed low albumin (2.9 gr/dl), high alkaline phosphatase (1448 units/l), high SGOT and SGPT (107 units/l and 128 units/l, respectively) with total billirubin of 1.38 (mg/dl), direct billirubin of 0.52 (mg/dl) and  $\gamma$ Gt: 440 (Normal < 40). Other positive findings included ANA: 1/640 speckled pattern, low hemoglobin: 9.1 (g/dl), mild eosinophilia (595/mm<sup>3</sup>) and positive occult blood in stool, with normal WBC, BUN, Na, K, Ca, PO4 and uric acid. Serum immunoelectrophoresis, abdominal sonography, fine needle aspiration of liver and endoscopic retrograde cholongiography were all normal. The report of skin biopsy indicated a lichen planus bolus type lesion. Colonoscopy detected points of inflammation with thick mucosa and biopsy was in favor of ulcerative colitis. Due to severe photophobia, she had previously consulted with an ophthalmologist revealing keratoconjuctivits sicca due to dry eye. Four months later, she was expired due to severe pneumonia and sepsis.

### DISCUSSION

A functional immune system requires a diverse T cell repertoire to eliminate all the possible pathogens, inhibit self reactivity and deal with malignancies. The production of an immense T cell repertoire depends on the normal physiological function of the thymus. Thymus acts as a vital organ for the development and maturation of T cells by contributing to the process of positive and negative selections. The consequence of this selection process during intra-thymic events is the elimination or suppression of autoreactive T cells. Any abnormality in thymus defects this selection mechanism and allows the autoreactive T cells to escape negative selection, thereby leads to autoim-

\*Corresponding Author: Dr. Seyyed Mohammad Ali Ghayumi, Internal Medicine Department, Nemazee Hospital, Shiraz University of Medical Scienses, Shiraz, Iran. TEL: (+) 98 711 627 2227, e-mail: sma\_ghayumi@yahoo.com

Thymoma with multiple autoimmune presentations

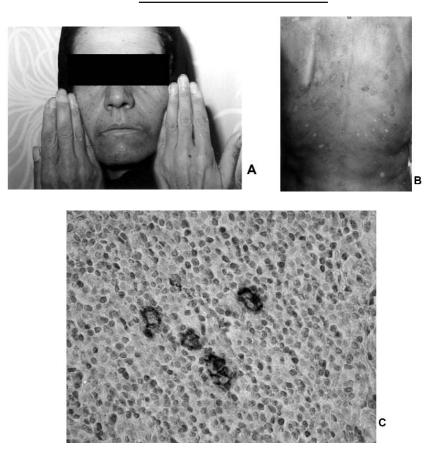

Figure 1. (A) Vitiligo lesions on the hands and face of the patient, (B) Lichen Planus lesions on the back of the patient, (C) Immunohistochemical staining for cytokeratine showing positive reaction in the cytoplasm of large neoplastic cells. The surrounding small cells are negative (250X)

mune diseases (1). Correspondingly, the association of thymoma with autoimmune disease is well established and its causal role in immune system is reported (2,3).

Thymomas and thymic carcinomas are unique tumors of the anterior mediastinum derived from thymic epithelial cells, frequently diagnosed in patients suffering from autoimmune disease (2-12). The neoplastic thymoma tissue can generate and export mature long lived T cells, which reflects the thymic pathology and may likely be associated with autoimmune disease (13). The question also arises in terms of improvement of autoimmune disease after thymectomy (14).

This is an interesting case because of the simultaneous presentation of a variety of immunological disorders including: thymoma, lichen planus, vitiligo, ulcerative colitis and keratoconjuctivitis sicca.

Myasthenia gravis is by far the most common disorder observed in approximately 30% of thymoma patients, followed by rheumatoid arthritis in 23%, pure red cell aplasia and hypogammaglobulinemia in 6% of the patients (15). Cutaneous disorders were found in about 20% of patients (cutaneous fungal disease, lichen planus, pemphigous vulgaris, myositis, and lupus-like disease) (16).

Lichen planus is a chronic inflammatory disease of the skin, rarely associated with a

#### Ghayumi SMA

thymoma and systemic diseases. Although its etiology is unknown, an autoimmune abnormality is considered to be a possible cause and with surgical treatment of the thymoma, the clinical manifestations can return to normal (17).

Ulcerative colitis is a nonspecific inflammatory disease though to be an immunemediated disorder; however, the coincidence of thymoma with ulcerative colitis is rare (18).

In conclusion, the author postulates that the causal effect on the structural integrity of thymus gland has created circumstances allowing the residual and quiescent autoreactive T cells, within the gland, to find a chance to migrate. As a result of this event, the tissue specific autoreactive T cells may proceed to their specific targets and give rise to multiple autoimmune disorder.

#### REFERENCES

Garza KM, Chan VS, Ohashi PS. T cell tolerance and autoimmunity. *Rev Immunogenet 2002*; 2(1):2-17.
Levy Y, Afek A, Sherer Y, et al. Malignant thymoma associated with autoimmune diseases: a retrospective study and review of the literature. *Semin Arthritis Rheum 1998*; 28(2):73-9.

3. Rothstein DH, Voss SD, Isakoff M, Puder M. Thymoma in a child: case report and review of the literature. *Pediatr Surg Int 2005*.

4. Hollinger HZ. Hypogammaglobulinemia, thymoma and ulcerative colitis. *Can Med Assoc J 1967*; **96(24)**:1584-6.

5. Tan RS. Thymoma, acquired hypogammaglobulinaemia, lichen planus, alopecia areata. *Proc R Soc Med* 1974; **67(3)**:196-8.

6. Ikeda J, Kohriyama T, Maruyama H, et al. A patient of myasthenia gravis complicated by lichen planus 9 years after thymectomy. *Rinsho Shinkeigaku 1999*; **39(6)**:625-8.

7. Mineo TC, Biancari F, D'Andrea V. Myasthenia gravis, psychiatric disturbances, idiopathic thrombocytopenic purpura, and lichen planus associated with cervical thymoma. *J Thorac Cardiovasc Surg 1996*; **111(2)**:486-7.

8. Ghigliotti G, Nigro A, Gambini C, Burroni A, et al. Lichen planus and thymoma. A case. Ann Dermatol Venereol 1995; **122(10)**:692-4.

9. Rothberg MS, Eisenbud L, Griboff S. Chronic mucocutaneous candidiasis-thymoma syndrome. A case report. *Oral Surg Oral Med Oral Pathol 1989*; **68(4)**:411-3.

10. Aronson IK, Soltani K, Paik KI, et al. Triad of lichen planus, myasthenia gravis, and thymoma. *Arch Dermatol* 1978; **114(2)**:255-8.

11. Chen HM, Tsai CP, Lin KP, et al. Myasthenia gravis complicated with hyperthyroidism, thymoma and serological evidence of systemic lupus erythematosus: a case report. *Zhonghua Yi Xue Za Zhi (Taipei) 1996*; **58(1)**:62-5.

12. Warlow R, Garlepp M, Dawkins R. Extractable nuclear antigen autoantibodies and their association with other autoantibodies and thymoma in myasthenia gravis. *J Neuroimmunol 1985*; **8(2-3)**:185-97.

13. Buckley C, Douek D, Newsom-Davis J, et al. Mature, long-lived CD4+ and CD8+ T cells are generated by the thymoma in myasthenia gravis. *Ann Neurol* 2001; **50**(1):64-72.

14. Tuncer Elmaci N, Ratip S, Ince-Gunal D, Tanridag T. Myasthenia gravis with thymoma and autoimmune haemolytic anaemia. A case report. *Neurol Sci 2003*; **24**(1):34-6.

15. Calista D. Oral erosive lichen planus associated with thymoma. Int J Dermatol 2001; 40(12):762-4.

16. Gibson LE, Muller SA. Dermatologic disorders in patients with thymoma. *Acta Derm Venereol* 1987; **67(4)**:351-6.

17. Ghigliotti G, Nigro A, Gambini C, et al. Lichen planus and thymoma. A case. Ann Dermatol Venereol 1995; **122(10)**:692-4.

18. Okubo K, Kondo N, Okamoto T, et al. Excision of an invasive thymoma: a cure for ulcerative colitis? *Ann Thorac Surg 2001*; **71(6)**:2013-5.